

# Study of 89 Cases of Peripheral Vascular Disease by CT Angiography

M Faruque<sup>1</sup>, AEMM Islam<sup>1</sup>, S Haque<sup>1</sup>, MT Islam<sup>2</sup>, MG Kibria<sup>1</sup>, M Hossain<sup>3</sup>, MA Salam<sup>1</sup>, F Rahman<sup>4</sup>, MA Hasnat<sup>1</sup>, HIL Rahman Khan<sup>1</sup>

<sup>1</sup>Department of Cardiology, Dhaka Medical college Hospital, <sup>2</sup> Department Radiology & Imaging, Holy Family Red Crescent Hospital, Dhaka <sup>3</sup> Department of Vascular surgery, NICVD, Dhaka

<sup>4</sup> Department of Cardiology, BSMMU, Dhaka

## Abstract:

### Key words:

CT angiogram,  
Peripheral  
vascular disease  
(PVD).

**Objective:** The purpose of this study was to observe the morphological pattern by CT angiography and risk factors for development of peripheral vascular disease in Bangladeshi patient suffering from peripheral vascular disease using a multidetector scanner in the evaluation of patients with peripheral vascular disease.

**Subject and Method:** Eighty nine patients with peripheral vascular disease who were referred for evaluation of peripheral vascular disease underwent CT angiography. We scanned patients from the level of the cerebral arteries to the pedal arteries in a single helical scan. CT angiograms were produced using maximum-intensity-projection, multiplanous reformation and reconstructions. Findings were graded according to nine categories: 1, normal (0% stenosis); 2, mild (1-49% stenosis); 3, moderate (50-74% stenosis); 4, severe (>75% stenosis); 5, tortuosity; 6, aneurysm, 7, calcification, 8, Arteriovenous malformation (AVM), and 9, haematoma.

**Results:** We found Most of the patients in our study were male (69 out of 89 patients). The mean age was  $54.49 \pm 18.36$  in male and  $49.45 \pm 17.89$  for female. Commonest risk factor in our study was hypertension 46.1%, followed by diabetes 30.3%, family history 27% smoking 23.6%, dyslipidaemia 13.5%. Stenosis (5.61%) was the predominate lesion followed by haematoma (4.49%), Arterio-venous malformation (4.49%). Abdominal aorta was mostly affected in the studied population (58.43%) followed by Lower limb (37.08%), Carotid (22.47%), Renal (7.87%) and Upper limb arteries (4.49%).

**Conclusion:** CT angiography is a noninvasive technique for the imaging of peripheral vascular disease. Since no data is available from a well designed study in PVD in our country, till then the data obtained from this study can be used in Bangladesh.

(*Cardiovasc. j.* 2011; 3(2): 155-162)

## Introduction

The peripheral arterial disease (PAD) generally refers to a disorder that obstructs the blood supply to upper and lower extremities, most commonly caused by atherosclerosis but may also result from thrombosis, embolism, vasculitis, fibromuscular dysplasia or entrapment. Where as the peripheral vascular disease includes PAD and other atherosclerotic conditions such as renal artery disease and carotid artery disease as well as vasculitis, vasospasm, venous thrombosis, venous insufficiency and lymphatic disorder.<sup>1</sup> Atherosclerosis is the leading cause of occlusive arterial disease of the extremities in patients over 40 years old, the highest incidence occurs in sixth

and seventh decades of life.<sup>2</sup> The pathology of PAD is similar to coronary artery disease. The most important risk factors are smoking, diabetes mellitus, hyperlipidaemia and hypertension.<sup>3</sup> Tobacco increases the relative risk 2-4 times, Diabetes also increase relative risk for PAD like smoking. Among patients with PAD diabetic patients are more likely to have amputation than non diabetic patients.<sup>4</sup> Distal disease affecting the tibial and peroneal arteries occurs more frequently in diabetes. Risk of PAD increase if total cholesterol and LDL are elevated. In Framingham study it is seen that probability of claudication in 70 years male smoker is 2.5% per 4 year, Which increases to 24% per 4 year when smoking is

associated with hypertension, hypercholesterolaemia and diabetes mellitus.<sup>5</sup> PAD affects large number of people world wide but more common in USA. It is estimated that 10 million people with symptomatic disease another 20-30 million people are asymptomatic. It is estimated that 10% of people over 60 years of age are affected and prevalence continues to increase with age. The cardinal symptoms of PAD include intermittent claudication and rest pain. The location of the symptom often relates to the site of the most proximal stenosis. Buttock, hip or thigh claudication typically occurs in patients with obstruction of aorta and iliac arteries. Calf claudication characterizes femoral or popliteal artery stenosis. Ankle and pedal claudication occurs in patients with tibial and peroneal artery disease. Similarly stenosis of the subclavian, axillary or brachial arteries may cause shoulder, biceps or forearm claudication respectively. Symptoms should resolve several minutes after cessation of effort. There may be impotence in male. Rest pain in legs worse at night relieved by hanging the leg over the edge of the bed. Extremities may be cold. It may be cyanosed; there may be pain, ulceration and gangrene in 50-100 % patients. On examination the limb is cold with dry skin and lack of hair. Pulse is diminished or absent. There may be ulceration; gangrene or dark discoloration usually starts at the toes. Death due to PAD is rare. Death occurs usually secondary to CAD or CVD. Relative risk of all cause of death is 2-6 fold higher than general people. Death rate increases with decrease of ABI. Five years mortality with ABI < 0.85 is 10% where as mortality approaches > 50% when ABI is < 0.40. Patients may be diagnosed by duplex ultrasonography, CT angiogram, MR angiogram. Conventional angiogram is gold standard for diagnosis.<sup>4</sup>

## Methods:

### Study Population

Peripheral C-T Angiogram was performed in 89 patients from 2006-2007 patients were referred for vascular insufficiency, severe back pain, neck swelling, uncontrolled hypertension and vertigo from outdoor patient department. This non invasive new Technology of C-T Angiogram procedure was done on 89 patients who are suffering from peripheral vascular disease. All the

procedures were done in Modern diagnostic Centre, Dhanmondi – 8, Dhaka.

We scanned patients from the level of the cerebral arteries to the pedal arteries in a single helical scan. CT angiograms were produced using maximum-intensity-projection reconstructions. Findings were graded according to nine categories: 1, normal (0% stenosis); 2, mild (1-49% stenosis); 3, moderate (50-74% stenosis); 4, severe (>75% stenosis); 5, tortuosity; 6, aneurysm, 7, calcification, 8, Arteriovenous malformation (AVM), and 9, haematoma.<sup>6</sup>

### Inclusion criteria:

- (1) Clinically suspected peripheral vascular disease.
- (2) Secondary Hypertension.
- (3) Neck swelling of vascular origin.
- (4) Vascular injury of Road Traffic Accident.

### Exclusion criteria:

- (1) Chronic renal failure.
- (2) Acute pulmonary oedema (LVF).
- (3) Congestive Cardiac Failure.
- (4) Valvular Heart disease.
- (5) Hypersensitivity to dye.
- (6) Non co-operative patient ( Psychosomatic disease)
- (7) Unconscious patient

### Procedure

Patient preparation typically involved placing the patient supine of the CT table without a pillow or foam wedge under the knees. The rationale for not putting any support under the knees is that the field of view should be enlarged to reconstruct the arteries of interest as they move anteriorly under the pillow. Any unnecessary increase in the field-of-view was avoided as this diminishes in-plane resolution. It may additionally be advantageous to place tape around the patient's knee and ankles. The rationale for taping is at the necessity to increase the field-of-view. Taping the feet helped to remind the patient to keep them immobile. Somatom Sensation 64 slice (Simens) CT angiogram machine was used. As soon as the primary CTA was completed, the reconstruction

of images below the knee should be prioritized and a quick assessment as the adequacy of these images made. If insufficient arterial opacification was present, then the second acquisition could be triggered at that time. This approach assures that the pedal vessels will be adequately assessed even in the setting of substantially prolonged circulation times. When assessing the peripheral arteries, contrast medium flow rates of at least 4 ml per second and preferably 5 ml per second were desirable. When imaging atherosclerotic occlusive disease, the scan range was extended from the supra-renal aorta through the toes in the setting of limb threatening ischaemia or to the ankles in the setting of claudication. The presence of stenosis (considered hemodynamically significant when greater than fifty percent), occlusions, and the lengths of these abnormalities are the most important clinical observations to be made. The product of scan times and the injection rate determined total volume of contrast administered. There were no complication related to C-T angio and all studies are technically adequate.

The scan direction was craniocaudal for Lower Limb CTA, with the range from the level of infrarenal aorta to the pedal arch; while for Upper Limb CTA; the scan direction was caudocranial from the level of aortic arch to the palmer arch.

The patients were instructed to continue quiet breathing for the duration of scan. The success of any CTA depends on the calculation of an accurate delay to start the acquisition of images after the injection of contrast, to get optimum arterial enhancement, not contaminated by the venous phase. The delay was calculated by using the test bolus technique.

#### Data Collection & Analysis

The demographic profile of all patients including age, sex was taken. The major risk factors of peripheral arterial disease i.e. diabetes, hypertension, smoking, dyslipidaemia and family history were taken in each patient. The peripheral arteries were studied- Carotid arteries, Abdominal Aorta, Upper limb arteries, Lower limb arteries and renal arteries. Morphological pattern of lesions were described in each involved artery. Data analysis was done in SPSS programme.

#### Results:

In all of our initial 89 patients, there has been no technical failure. The procedure has been well tolerated and in no study was there image degradation due to motion artifacts. Patients of peripheral vascular disease, with symptoms of decreased or absent pulses, claudication or rest pain also underwent CTA.

**Table-I**  
*Age distribution of ct angiography patients (n=89)*

Age group	Sex		Total	Percentage	P value
	Male	Female			
Upto 30	9	4	13	14.6	0.61NS
31-40	7	4	11	12.4	
41-50	9	1	10	11.2	
51-60	18	4	22	24.7	
61-70	14	5	19	21.3	
71 & above	12	2	14	15.7	
Total	69	20	89	100.0	

**Table-II**  
*Mean age by sex (Male=69, Female=20)*

Sex	Mean	SD	P Value
Male	54.49	18.36	NS
Female	49.45	17.89	

**Table-III**  
*Distribution of risk factors of the patients*

Risk factors	Positive		Total	Percentage	P Value
	Male	Female			
Diabetes	21	6	27	30.3	NS
Hypertension	34	7	41	46.1	NS
Smoking	21	0	21	23.6	S
Dyslipidaemia	9	3	12	13.5	NS
Family history	21	3	24	27	NS

**Table-IV**  
*Distribution of the involved peripheral artery diseases by sex*

Arteries involved	Normal		Total	Percentage	Abnormal		Total	Percentage
	Male	Female			Male	Female		
Carotid	56	13	69	77.53	13	7	20	22.47
Abdominal aorta	23	14	37	41.57	46	6	52	58.43
Upper limb	68	17	85	95.51	1	3	4	4.49
Lower limb	37	19	56	62.92	32	1	33	37.08
Renal	64	18	82	92.13	5	2	7	7.87

**Table-V**  
*Morphology Pattern of Carotid Artery by sex (n=89)*

Carotid Artery	Male	Female	Total	Percentage
Mild Stenosis	1	3	4	4.49
Moderate Stenosis	1	0	1	1.12
Tortuous	1	1	2	2.25
Aneurysm	2	1	3	3.37
Calcification	1	1	2	2.25
AVM	3	1	4	4.49
Haematoma	4	0	4	4.49
Normal	56	13	69	77.53
Total	69	20	89	100.00

Table I shows age and sex distribution of the study population. It shows most of the patients were above 50yrs of age. Age and sex differences were not statistically significant.

Table II shows Mean age in male and female were  $54.49 \pm 18.36$  and  $49.45 \pm 17.89$  which was not significant statistically.

Table III shows distribution of risk factors in both sexes. Most of the patients were hypertensive (46.1%) followed by diabetes (30.3%) and smoking (23.6%). Except smoking other risk factors did not vary significantly in two sexes.

Table-IV shows involvement of the peripheral arteries and their sex distribution. It shows abdominal aorta was the most affected artery 58.43%, followed by lower limb arteries 37.08%, carotid arteries 22.47%, renal arteries 7.87% and upper limb arteries 4.49%. Involvement of the peripheral arteries did not vary significantly in both sexes.

Table V shows morphological pattern of involved carotid arteries and their distribution in both sexes. Most commonly found lesion was stenosis (5.61%), followed by haematoma (4.49%), Arterio-venous malformation (4.49%).



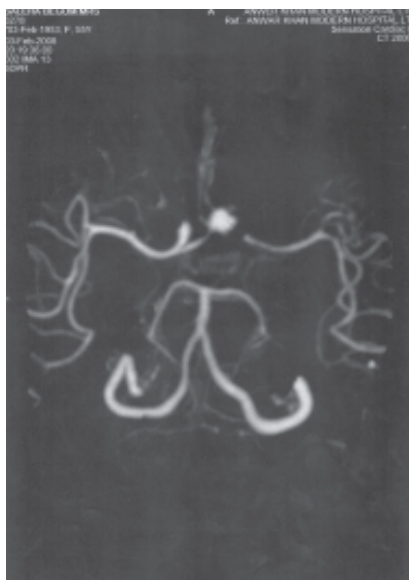

**Fig.-1:** Cerebral Angiogram as shown in CT



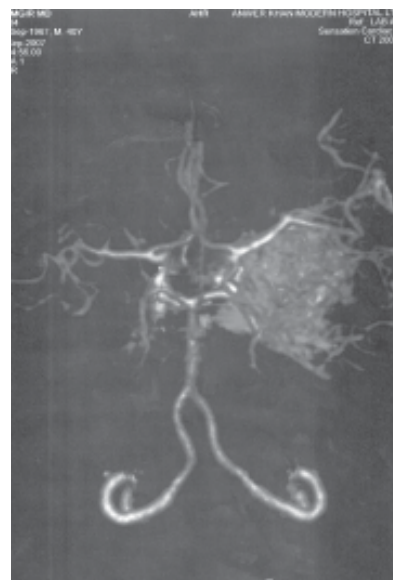

**Fig.-2:** Cerebral Angiogram as shown in CT

**Table-VI**  
*Morphology Pattern of Abdominal Aorta by sex (n=89)*

Abdominal aorta	Male	Female	Total	Percentage
Mild Stenosis	4	2	6	6.74
Moderate Stenosis	26	2	28	31.46
Severe Stenosis	7	0	7	7.87
Tortuous	0	1	1	1.12
Thrombus	1	0	1	1.12
Aneurysm	3	0	3	3.37
Calcification	5	1	6	6.74
Normal	23	14	37	41.57
<b>Total</b>	<b>69</b>	<b>20</b>	<b>89</b>	<b>100.00</b>



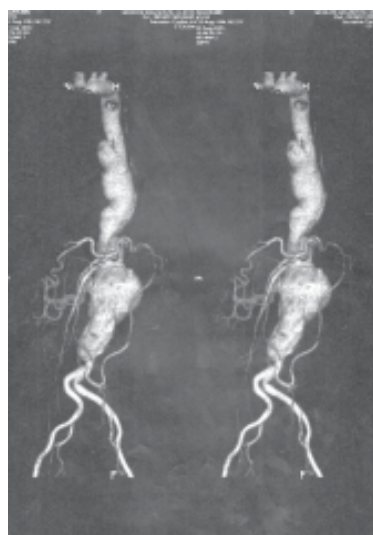

**Fig.-3:** Abdominal aneurysm affecting supra and infra renal region



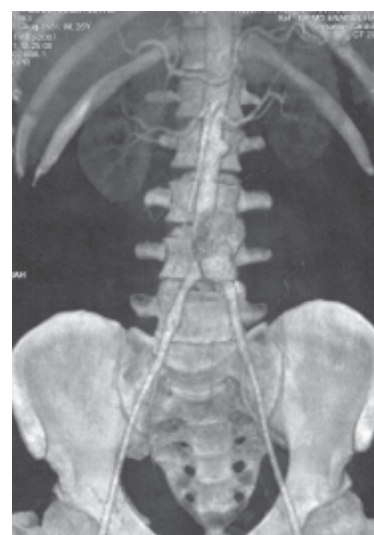

**Fig.-4:** Extra vascular mass compressing the lower part of the abdominal aorta near its bifurcation



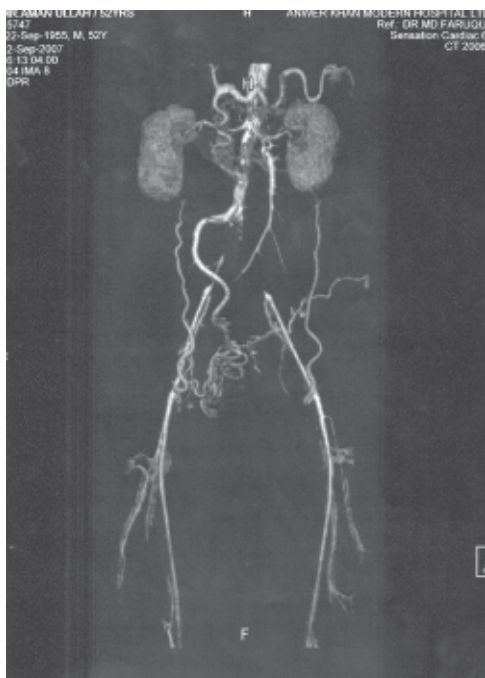

**Fig.-5:** PVD affecting right and left common iliac artery.



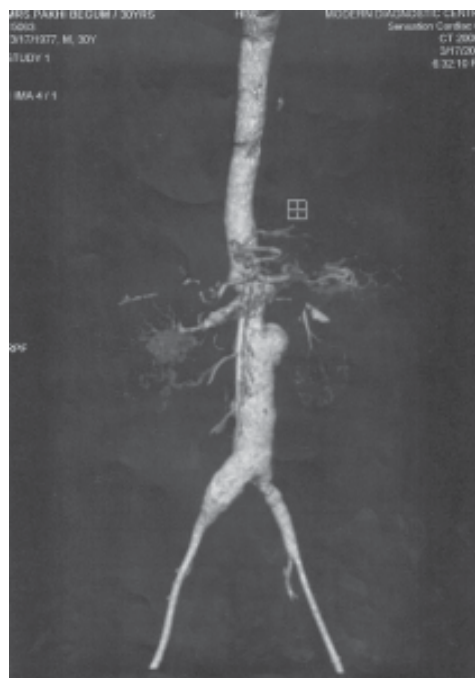

**Fig.-6:** Aneurysm affecting infra renal aorta and right common iliac artery.

**Table-VII**  
*Morphology Pattern of Upper Limb Artery by sex (n=89)*

Upper limb artery	Male	Female	Total	Percentage
Mild Stenosis	0	1	1	1.12
Moderate Stenosis	0	0	0	0
Severe Stenosis	0	0	0	0
Tortuous	0	2	2	2.25
Thrombus	0	0	0	0
Aneurysm	1	0	1	1.12
Calcification				
Normal	68	17	85	95.51
<b>Total</b>	<b>69</b>	<b>20</b>	<b>89</b>	<b>100.00</b>

**Table-VIII**  
*Morphology Pattern of Lower Limb Artery by sex (n=89)*

Lower limb artery	Male	Female	Total	Percentage
Mild Stenosis	2	0	2	2.25
Moderate Stenosis	13	1	14	15.73
Severe Stenosis	3	0	3	3.37
Tortuous	0	0	0	0
Thombus	0	0	0	0
Aneurysm	0	0	0	0
Calcification	14	0	14	15.73
Normal	37	19	56	62.92
<b>Total</b>	<b>69</b>	<b>20</b>	<b>89</b>	<b>100.00</b>

**Table-IX**  
*Morphology Pattern of Renal Artery by sex (n=89)*

Renal artery	Male	Female	Total	Percentage
Mild Stenosis	1	0	1	1.12
Moderate Stenosis	1	0	1	1.12
Severe Stenosis	1	0	1	1.12
Tortuous	0	0	0	0
Thrombus	0	0	0	0
Aneurysm	2	2	4	4.49
Calcification	0	0	0	0
Normal	64	18	82	92.13
Total	69	20	89	100.00

Table VI shows morphological pattern of involved abdominal aorta and their distribution in both sexes. Most commonly found lesion was stenosis (46.07), followed by calcification (6.74%), aneurysm (3.37%).

Table VII shows morphological pattern of involved upper limb arteries and their distribution in both sexes. Most commonly found lesion was tortuosity (2.25%), followed by stenosis (1.12%), aneurysm (1.12%).

Table VIII shows morphological pattern of involved lower limb arteries and their distribution in both sexes. Most commonly found lesion was stenosis (5.61%), followed by haematoma (4.49%), Arterio-venous malformation 4.49%.

Table IX shows morphological pattern of involved carotid arteries and their distribution in both sexes. Most commonly found lesion was stenosis (5.61%), followed by haematoma (4.49%), Arterio-venous malformation 4.49%.

### Discussion:

This retrospective observational study was done to evaluate the pattern of peripheral vascular diseases and to evaluate CT angiogram as a diagnostic tool for peripheral vascular diseases. It is the first study with CT angiogram in Bangladeshi patient. We want to show not the efficacy of the procedure but to show the pattern and severity of the peripheral vascular disease and its correlation with risk factors.

We evaluated 89 patients with clinical suspicion of PVD by CT angiogram. Most of the patients in our

study were male (69 out of 89 patients). The mean age was  $54.49 \pm 18.36$  in male and  $49.45 \pm 17.89$  for female. This difference is not significant. Most of the patients in our series were more than 50yrs of age (61.7%). This also correlates with the study of Norgren et al. <sup>7</sup>

The commonest risk factor in our study was hypertension 46.1%, followed by diabetes 30.3%, family history of atherosclerotic coronary and peripheral vascular diseases 27% smoking 23.6%, dyslipidaemia 13.5%. In a prospective study Price et al have shown that the combined effect of smoking on the cardiovascular risk factor has influence on peripheral arterial disease.<sup>8</sup> Explanation for the effect of cigarette smoking on the development of peripheral arterial disease have been described.<sup>9,10</sup> which may reflect the gender difference in this series as none of the female subject in this study had history of smoking. Such mechanisms could include a direct toxic effect of whole smoke, nicotine and/or carbon monoxide on endothelial cells, increased platelet reactivity and aggregability, and/or a detrimental effect of the elevated white blood cell count found consistently in smokers.<sup>11</sup> Diabetes mellitus was also shown as a major risk factor for atherosclerotic peripheral arterial disease. Other risk factors associated with PVD in this study also correlates with other studies.<sup>12</sup>

Abdominal aorta was mostly affected in the studied population (58.43%). Lower limb (37.08%), Carotid (22.47%), Renal (7.87%) and Upper limb arteries were affected according to decreasing frequency. Involvements of the peripheral arteries do not vary

significantly in both sexes. Stenosis (5.61%) was the predominate lesion followed by haematoma (4.49%), Arterio-venous malformation (4.49%) As atherosclerosis is the main pathogenesis of the peripheral vascular disease, according to the observation, morphological prevalence of lesions can be done from different arterial segments.

### Limitation

The major drawback of CTA is large amount of intravenous contrast and the ionizing radiation involved. Also, no information is obtained regarding the flow direction and velocity. In addition, CTA may fail to demonstrate short segment stenosis, apart from the fact that horizontally oriented branches are poorly visualized, thus significant lesions may be missed in certain instances. Total number of patients in this study was also small. Despite these limitations, the vast majority of examinations we performed were considered sufficiently diagnostic to avoid more invasive imaging.

### Conclusion:

Our initial experience of CT angiography with MSCT has shown that it is a promising new, fast and non-invasive imaging modality that can be utilized effectively in the evaluation of peripheral vasculature. Some of the inherent limitations of the technique and the time consumed in post-processing can be overcome with future workstation and technology advances. Thus it would be appropriate to conclude that CTA is clearly emerging as a screening tool in patients of

peripheral vascular disease. CT angiography is a noninvasive technique for the imaging of peripheral vascular disease. Since no data is available from a well designed study in PVD in our country, till then the data obtained from this study can be used in Bangladesh. As the software of CT angiogram is developing day by day, in near future at least in some cases it will replace the invasive angiogram.

**Acknowledgement :**Mr. Mostafizur Rahman, Mr. Nurul Islam, Mr. Monir Ahmed, Mst. Nasima Yesmin.

### References:

1. Creager M A , Libby P. Peripheral Artery Disease. In: Libby P, Bonow RO, Mann D L, Zipes D P, Braunwald E. Eds. Braunwald Heart Disease. A textbook of Cardiovascular Medicine. 7th edn, Philadelphia: Elsevier Saunders, 2008:1491-1514.
2. Hiatt W R, Medical management of peripheral Arterial Disease and claudication. N Eng J Med 2001. 344. 1608-1621.
3. Bloomfield P, Bradbury A, Grubb NR, Newby DE. Cardiovascular disease. In: Boon NA, Colledge NR, Walker RB. Eds. Davidson's Principle and practice of Medicine. 20th edn, Edinburgh :Churchill Livingstone, 2006: 601-610.
10. Powell JT. Smoking. In: Fowkes FGR, ed. Epidemiology of Peripheral Vascular Disease. Berlin: Springer-Verlag, 1991:141-53.
11. Friedeman GD, Siegelau AB, Seltzer CC, Feldman R, Collen MF. Smoking habits and the leukocyte count. Arch Environ Health 1973; 26: 137-43.
12. Al-Delaimy WK, Merchant AT, Rimm EB, Will ett WC, Stampfer MJ, Hu FB. Effect of type 2 diabetes and its duration on the risk of peripheral arterial disease among men. Am J Med 2004; 116: 236-40.